



Review Article

Practical management of severe acute pancreatitis

Karim Hamesch^a, Marcus Hollenbach^b, Lucía Guilabert^c, Tobias Lahmer^d, Alexander Koch^{a,*}^a Medical Clinic III, Gastroenterology, Metabolic Diseases and Intensive Care, University Hospital RWTH Aachen, Aachen, Germany^b Department of Gastroenterology, Endocrinology, Infectious Diseases, University of Marburg UKGM, Marburg, Germany^c Department of Gastroenterology, Dr. Balmis General University Hospital- Instituto de Investigación Sanitaria y Biomédica de Alicante (ISABIAL), Alicante, Spain^d Clinic for Internal Medicine II, Klinikum rechts der Isar der Technischen, University of Munich, Munich, Germany

ARTICLE INFO

Keywords:

Pancreas
Gastroenterology
Emergency medicine
Critical illness
Acute necrotizing pancreatitis
Endoscopy
Self expandable metallic stents

ABSTRACT

Acute pancreatitis (AP) represents one of the most common reasons for hospital admission and intensive care treatment in internal medicine. The incidence of AP is increasing, posing significant financial burden on healthcare systems due to the necessity for frequent medical interventions. Severe acute pancreatitis (SAP) is a potentially life-threatening condition with substantial morbidity and mortality. The management of SAP requires prolonged hospitalization and the expertise of a multidisciplinary team, comprising emergency physicians, intensivists, internists, gastroenterologists, visceral surgeons, and experts in nutrition, infectious disease, endoscopy, as well as diagnostic and interventional radiology. Effective management and beneficial patient outcomes depend on continuous interdisciplinary collaboration.

This review synthesizes recent evidence guiding the practical management of SAP, with a particular focus on emergency and intensive care settings. Both established as well as new diagnostic and therapeutic paradigms are highlighted, including workup, risk stratification, fluid management, analgesia, nutrition, organ support, imaging modalities and their timing, along with anti-infective strategies. Furthermore, the review explores interventions for local and vascular complications of SAP, with particular attention to the indications, timing and selection between endoscopic (both endoscopic retrograde cholangiopancreatography (ERCP) and endoscopic ultrasound (EUS)), percutaneous and surgical approaches. Similarly, the management of biliary AP due to obstructive gallstones, including the imaging, timing of ERCP and cholecystectomy, are discussed. By integrating new evidence with relevant guidance for everyday clinical practice, this review aims to enhance the interdisciplinary approach essential for improving outcomes in SAP management.

1. Initial management

1.1. Diagnosis

Diagnosis of acute pancreatitis (AP) is based on the Revised Atlanta Classification[1] (Table 1) requiring at least two of three criteria: i) typical epigastric pain radiating to the back, ii) serum lipase (or the less

specific amylase) levels elevated at least three times their upper limit of normal and/or iii) characteristic imaging findings. Other causes of elevated lipase should be considered in unclear cases (Table 2) [2–4]. Imaging in the emergency room (ER) is only necessary to confirm AP in atypical presentation, in case of doubt or when other life-threatening conditions must be excluded. For this, an abdominal ultrasound may suffice. CT for assessment of severity or complications should be

Abbreviations: ABP, Acute biliary pancreatitis; ACS, Abdominal compartment syndrome; AIT, Anti-infective therapy; ANC, Acute necrotic collection; ANP, Acute necrotizing pancreatitis; AP, Acute pancreatitis; APFC, Acute peripancreatic fluid collection; BUN, Blood urea nitrogen; CBD, Common bile duct; CCY, Cholecystectomy; CRP, C-reactive protein; CT, Computed tomography; DPDS, Disconnected pancreatic duct syndrome; EN, Enteral nutrition; ER, Emergency room; ERCP, Endoscopic retrograde cholangiopancreatography; ESPEN, European Society for Clinical Nutrition and Metabolism; EUS, Endoscopic ultrasound; IAP, Intraabdominal pressure; ICU, Intensive care unit; LAMS, Lumen-apposing metal stent; MAP, Mean arterial pressure; MPD, Main pancreatic duct; MRCP, Magnetic resonance cholangiopancreatography; MRI, Magnetic resonance imaging; PEEP, positive end-expiratory pressure; PFC, Peripancreatic fluid collection; PP, Pancreatic pseudocyst; PCT, Procalcitonin; PS, Plastic stents; RCT, Randomized controlled trial; SAP, Severe acute pancreatitis; SIRS, Systemic inflammatory response syndrome; TPN, Total parenteral nutrition; VARD, Video-assisted retroperitoneal drainage; WON, Walled-off necrosis.

* Corresponding author at: Medical Clinic III, Gastroenterology, Metabolic Diseases and Intensive Care, University Hospital RWTH Aachen, Pauwelsstr, 30, 52074 Aachen, Germany.

E-mail address: akoch@ukaachen.de (A. Koch).

<https://doi.org/10.1016/j.ejim.2024.10.030>

Received 31 July 2024; Received in revised form 29 October 2024; Accepted 30 October 2024

Available online 29 November 2024

0953-6205/© 2024 The Authors. Published by Elsevier B.V. on behalf of European Federation of Internal Medicine. This is an open access article under the CC BY license (<http://creativecommons.org/licenses/by/4.0/>).

Table 1
Severity grades of acute pancreatitis based on the revised Atlanta classification.

Pancreatitis Severity Grade (Revised Atlanta Classification)
Mild acute pancreatitis (MAP):
• No organ failure • No local or systemic complications
Moderately severe acute pancreatitis (MSAP):
• Organ failure that resolves within 48 h (transient organ failure) AND/OR
• Local or systemic complications without persistent organ failure
Severe acute pancreatitis (SAP):
• Persistent organ failure (>48 h) of one or several organs

The revised Atlanta classification from 2012 is an international consensus for classifying the severity of acute pancreatitis. It also provides standardized terminology for its complications (not shown here).

Table 2
Possible conditions associated with elevated serum amylase or lipase.

Conditions associated with elevated amylase	Conditions associated with elevated lipase
• Macroamylasemia • Pancreatic disease (e.g., pancreatitis, complications of pancreatitis, trauma, surgery, ERCP, ductal obstruction, tumor, cystic fibrosis) • Gastrointestinal disease (e.g., cholecystitis, appendicitis, obstruction, perforation, complicated peptic ulcer, celiac disease, IBD, severe gastroenteritis, acute mesenteric ischemia, abdominal aortic aneurysm) • Gynecologic disease (e.g., pregnancy, ectopic pregnancy, ovarian cysts, pelvic inflammatory disease) • Renal failure • Liver failure or cirrhosis • Pulmonary diseases (e.g., ARDS, pneumonia, embolism, infarction, neoplasm) • Type 2 diabetes or ketoacidosis • Surgery or trauma (abdominal, cardiac) • Shock • Skin injuries (e.g., severe burns, Toxic Epidermal Necrolysis, Steven Johnson Syndrome) • Infectious diseases (e.g., HIV, COVID-19) • Transplant (liver, kidney, heart or bone marrow) • Neoplasms • Drugs • Salivary gland disease • Anorexia nervosa, bulimia • Alcoholism • Idiopathic	• Macrolipasemia • Pancreatic disease (e.g., pancreatitis, complications of pancreatitis, trauma, surgery, ERCP, ductal obstruction, tumor) • Gastrointestinal disease (e.g., cholecystitis, appendicitis, obstruction, perforation, complicated peptic ulcer, celiac disease, IBD, severe gastroenteritis, acute mesenteric ischemia, abdominal aortic aneurysm) • Renal failure • Liver failure • Pulmonary diseases (e.g., ARDS, pneumonia, embolism, infarction, neoplasm) • Type 2 diabetes or ketoacidosis • Surgery or trauma (abdominal, cardiac) • Shock • Skin injuries (e.g., severe burns, Toxic Epidermal Necrolysis, Steven Johnson Syndrome) • Infectious diseases (e.g.: HIV, COVID-19) • Transplant (liver, kidney, heart or bone marrow) • Hypertriglyceridemia • Drugs • Alcoholism • Idiopathic

There are multiple causes for elevated amylase and/or lipase in the serum. It is sufficient to measure on of these enzymes while serum lipase is more specific than serum amylase for diagnosing acute pancreatitis.

Abbreviations: ARDS: acute respiratory distress syndrome, COVID-19: coronavirus infection disease 19; HCV: hepatitis C virus; HIV: human immunodeficiency virus; ERCP: endoscopic retrograde cholangiopancreatography; IBD: inflammatory bowel disease.

postponed for at least 48–96 h as performing it earlier might underestimate them [1,3,5].

Initial laboratory workup includes blood cell count, electrolytes,

creatinine, blood urea nitrogen (BUN), cholestasis parameters, and C-reactive protein. Further details are provided in Fig. 1.

1.2. Treatment

Although no specific therapy for the early phase is available, fluid resuscitation (FR), adequate pain management, as well as nutritional support are key steps that should be initiated as early as possible.

Regarding FR, several trials have compared lactated Ringer’s versus normal saline. Recent guidelines[3] suggest lactated Ringer’s as the preferred fluid based on meta-analyses that show some benefits (e.g., less systemic inflammation, admission to the intensive care unit (ICU) and local complications) [6,7]. However, data are heterogeneous warranting additional research. Likely more important than the fluid type is the fluid rate. In a recent randomized controlled trial (RCT)[8], moderate FR was less likely to cause fluid overload than aggressive FR with similar clinical outcomes. Accordingly, in patients without hypovolemia, a fluid rate of 1.5 ml/kg/hour appeared to be the preferred choice. In case of hypovolemia, a bolus of 10 ml/kg in two hours should be administered first. An important aspect was the regular assessment of the volume status consecutively adjusting the fluid rate. Intravenous fluids can be discontinued once the patient tolerates oral feeding and seems euvoletic[9]. In patients with difficulties in volume management or with hemodynamic impairment, special care should be taken to avoid fluid overload (details in Fig. 1).

Effective pain management is essential and should also be initiated as soon as possible. However, as evidence is scarce, no clear strategy for pain control can be recommended. Opioids and non-steroidal anti-inflammatory drugs are frequently used and meta-analyses have shown no difference in pain control in the first hours of admission or the need for rescue analgesia[10]. Metamizol, where available, is a good alternative although more studies are needed for confirmation[11]. A recent RCT has also evaluated the role of cyclooxygenase-2 inhibitors with better pain relief and less severe AP but confirmation is also needed[12]. Epidural analgesia had been suggested as a good option for pain control and was associated with reduced mortality[13], but a recent RCT failed to prove these results[14].

Regarding nutrition, several RCTs have shown that early oral feeding is safe and associated with a shorter hospital stay and costs without increasing complications. Hence, if patients tolerate food, they should start a low-fat solid diet as soon as possible [15–18]. If oral feeding is not tolerated/feasible, enteral nutrition (EN) can be considered (details in the ICU chapter).

1.3. Etiology workup

A first approach to etiology should be part of initial management as some AP causes need specific treatment which in turn avoid AP

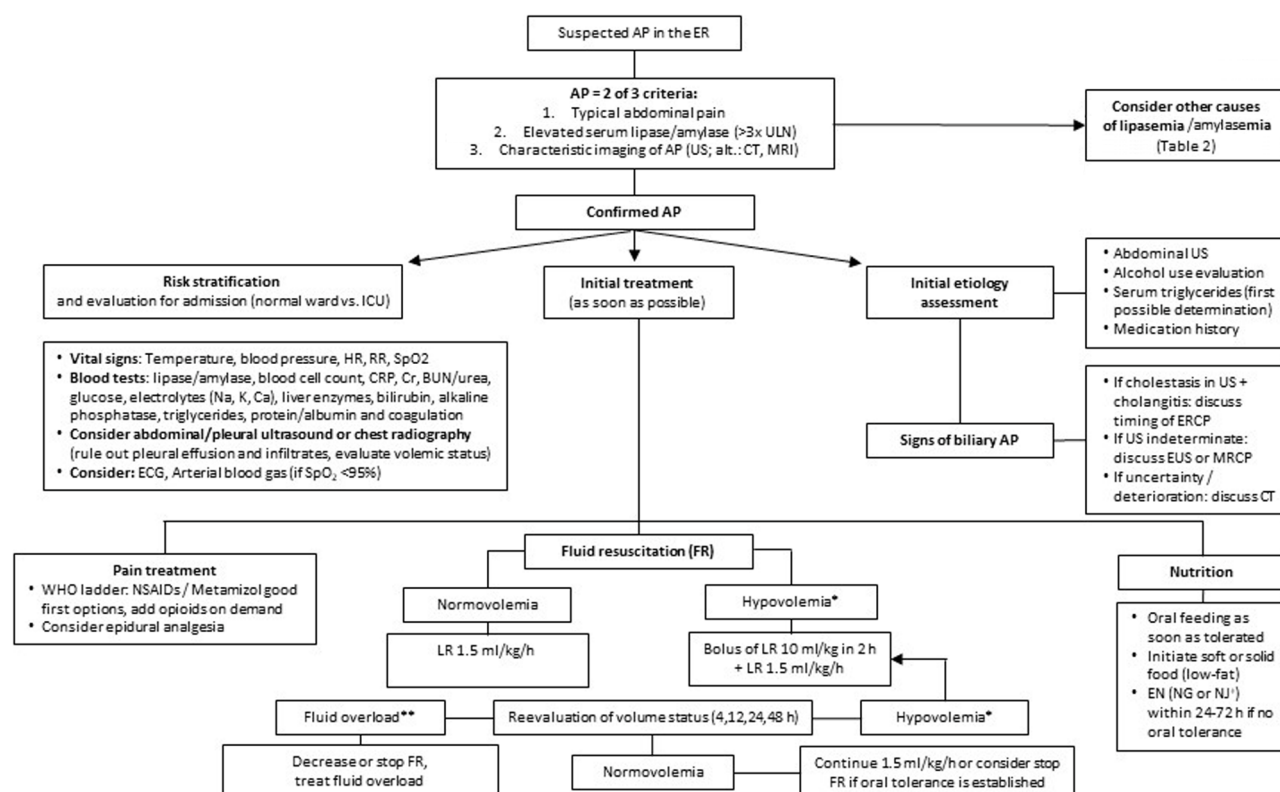

Fig. 1. Initial management of acute pancreatitis (AP) in the emergency room (ER).

A proposed algorithm of the most important diagnostic and therapeutic measures that should be performed in the ER are depicted. * Hypovolemia criteria⁸: Baseline creatinine >1.1 mg/dL or blood urea nitrogen (BUN) >20 mg/dL (equivalent to urea >42.8 mg/dL), hematocrit >44%, increase in creatinine and/or BUN and/or urea from the previous value, urine output <0.75 mL/kg/h, systolic blood pressure <90 mmHg without other explanation than hypovolemia, signs and/or symptoms of dehydration. ** Fluid overload [8]: Suspicion of fluid overload defined by the presence of at least 1 of the following 3 criteria, definitive fluid overload at least 2: i) Hemodynamic-imaging evidence (at least 1): A. Non-invasive diagnostic evidence of heart failure (i.e., echocardiographic) B. Radiographic evidence of pulmonary congestion C. Invasive hemodynamic monitoring suggesting evidence of heart failure [i.e., pulmonary capillary wedge pressure (or left ventricular end-diastolic pressure) >18 mmHg, right arterial pressure (or central venous pressure) >12 mmHg, or cardiac index <2.2 L/min per m²], ii) symptoms: dyspnea and iii) signs (at least 1): A. Peripheral edema B. Pulmonary rales C. Increased jugular venous pressure or hepatojugular reflux, or both. + a NJ tube may be considered in case of gastric outlet obstruction. Abbreviations: alt.: alternatively; CRP: C-reactive protein; Ca, calcium; Cr: creatinine; CT: computed tomography; EN: enteral nutrition; ECG: electrocardiogram; ER: emergency room; EUS: endoscopic ultrasound; FR: fluid resuscitation; h: hour; HR: heart rate; ICU: Intensive care unit; K, potassium; Kg: kilogram; LR: lactated Ringer solution; ml: milliliter; MRCP: magnetic resonance cholangiopancreatography; MRI: magnetic resonance imaging; Na, sodium; NG: nasogastric tube; NJ: nasojugal tube; NSAIDs: non-steroidal anti-inflammatory drugs; RR: respiratory rate; SpO₂: peripheral oxygen saturation; ULN: upper limit of normal reference value; US: ultrasound; WHO: World Health Organization.

Table 3

Possible etiologies of acute pancreatitis.

Causes of acute pancreatitis
Gallstones
Alcohol
Hypertriglyceridemia (usually >1000 mg/dl)
Drugs (e.g. thiopurines, asparaginase, didanosine, valproic acid, mesalamine)
Post-ERCP
Post- trauma (blunt or penetrating force) or postoperative
Autoimmune pancreatitis (Type 1 and 2)
Infectious diseases (e.g. cytomegalovirus, Mumps virus, Epstein-Barr virus, toxoplasma)
Hypercalcemia (e.g. Primary hyperparathyroidism)
Anatomical anomalies (pancreas divisum, annular pancreas)
Obstructive (pancreatic tumors or cysts, more frequently IPMN)
Toxins (e.g., scorpion bites)
Sphincter of Oddi Dysfunction
Genetic alterations (PRSS1, CFTR, SPINK1, CTSC)
Associated conditions: diabetes, obesity, smoking

The most common/typical reasons for acute pancreatitis are listed above from more to less frequent. However, despite the various etiologies that are not fully listed here, some cases remain idiopathic.

Abbreviations: AP: acute pancreatitis; CFTR: cystic fibrosis transmembrane conductance regulator; CTSC: chymotrypsin C channel; ERCP: endoscopic retrograde cholangiopancreatography; PRSS1: serine protease 1; IPMN: intraductal papillary mucinous neoplasm; SPINK1: serine protease inhibitor Kazal type 1.

recurrence. Gallstones are the major cause of AP; hence, abdominal ultrasound (within 48 h) should be performed [15,19–21]. Elevated liver enzymes orientate this diagnosis with high positive predictive value. In case of normal ultrasound, but elevated liver enzymes, a second ultrasound should be considered as the accuracy increases around 20% [22, 23]. If biliary etiology is still suspected, magnetic resonance cholangiopancreatography (MRCP) or endoscopic ultrasound (EUS, with better diagnostic yield although less available) should be performed. [24,25] However, it seems that the diagnostic yield of EUS is better after recovery.[26] Alcohol as the second most common cause should be evaluated to determine the need for withdrawal treatment [15,27–29]. Hypertriglyceridemia is another treatable cause with specific management, hence serum triglyceride levels should be obtained early [15,19, 28]. Medication history should be reviewed to avoid potentially etiological drugs [15,19,28]. Further causes are given in Table 3.

2. Risk stratification

About 20–40% develop severe acute pancreatitis (SAP), which can be associated with single or multiple organ dysfunction requiring intensive care [30,31]. As SAP is associated with mortality rates up to 30%, prompt identification of patients who are prone for organ failure at an

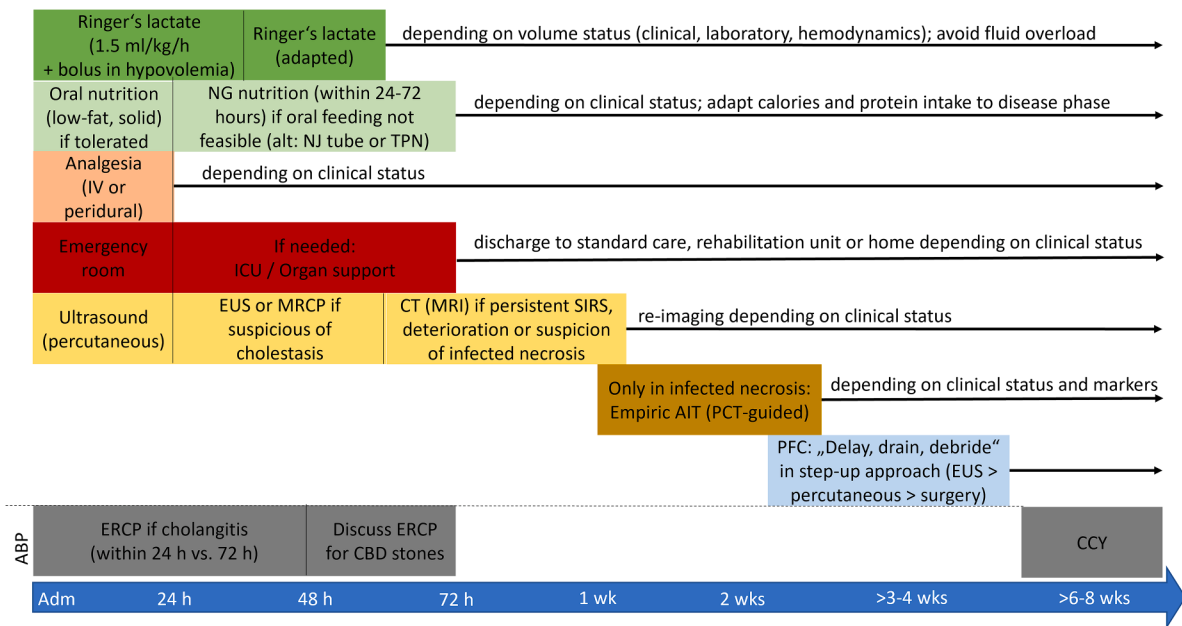

Fig. 2. Timing of management measures in severe acute pancreatitis. The typical timeline of the most relevant management measures in severe acute pancreatitis is depicted. The lowest row applies to acute biliary pancreatitis (ABP) while all other management measures apply to all etiologies. In ABP, the indications for ERCP are mainly restricted to cholangitis and persistent choledocholithiasis (with a tendency to longer time intervals). In the follow-up phase after discharge, patients should be evaluated for signs of chronic pancreatitis (e.g., diabetes mellitus, exocrine pancreatic insufficiency) and obstructive symptoms that may arise from PFC. In patients >40 years old and idiopathic AP, cross-sectional imaging to rule out pancreatic cancer should be performed at the latest 3 months after AP onset. In case of PFC drainage, a magnetic resonance cholangiopancreatography (or contrast-enhanced computed tomography) should be evaluated to ascertain the presence of disconnected pancreatic duct syndrome and to quantify the resolution of PFC in order to determine further drainage therapy. Abbreviations: Adm, admission; ABP, acute biliary pancreatitis; AIT, anti-infective therapy; CBD, common bile duct; CCY, cholecystectomy; CT, computed tomography (contrast-enhanced); EUS, endoscopic ultrasound; ERCP, endoscopic retrograde cholangiopancreatography; h, hour; ICU, intensive care unit; IV, intravenous; MRI, magnetic resonance imaging (contrast-enhanced); NG, nasogastric; NJ, nasojejunal; PCT, procalcitonin; PFC, peripancreatic fluid collection; SIRS, systemic inflammatory response syndrome; TPN, total parenteral nutrition; wk/wks, week/weeks.

early stage is important [29,30].

Parameters that are typically associated with SAP are summarized in table 5[3]. Scoring systems for risk stratification and prediction of SAP were widely developed, however, evidence on their predictive performance is variable[30]. Hence, scores should not supersede clinical assessment. Their value rather lies in excluding a severe course (good negative predictive value) while there is no score that is universally effective across all forms of AP [29,31,32]. Within the scoring landscape, the Ranson criteria, the Acute Physiology and Chronic Health Evaluation II (APACHE II), the Simplified Acute Physiology Score (SAPS II), Sequential Organ Failure Assessment (SOFA), CT severity index (CTSI), and the Bedside Index of Severity in Acute Pancreatitis (BISAP) score are the most recommended [32,33]. As all these scores have their place in SAP management, the BISAP score is regarded as probably the most accurate and applicable in routine practice for predicting severity, death, and organ failure [32,33].

As there are no SAP-specific criteria for ICU admission, proper clinical judgement, ideally in a multidisciplinary approach, will be necessary to decide whether a patient should be admitted to the normal ward, intermediate care or intensive care unit.

3. Intensive care therapy

The management of SAP in the ICU is primarily supportive and based on fluid administration, enteral nutrition, organ support, and, anti-infective treatment; all of which adapted to the disease phase (Fig. 2). Patients and their relatives should be informed early on that the hospital stay might be rather long and that social workers and psychologists can support.

3.1. Fluid management

SAP is characterized by a systemic inflammatory response syndrome with capillary leakage, intravascular loss of fluid, and vasodilatation [34,35]. This results in hypovolemic and distributive shock, which in turn causes severe microcirculatory dysfunction and ultimately multi-organ failure[36]. In general, early FR is regarded as the initial fundamental treatment [29,37–39]. However, an individually tailored volume management is essential to avoid the deleterious effects of fluid overload (e.g., acute respiratory distress syndrome or abdominal compartment syndrome (ACS))[40].

ACS is defined as an intra-abdominal pressure (IAP) >20 mmHg (measured via urinary bladder catheter) with concomitant new onset of organ dysfunction. ACS, due to its high morbidity and mortality, requires urgent management (Table 5). However, interventional management of ACS is controversial (e.g., timing, modality) as adequately designed RCTs are lacking [41,42]. However, decompressive laparotomy is effective in rapidly reducing IAP[42]. Hence, multidisciplinary team discussion should weigh the morbidity and complications of an open abdomen after decompressive laparotomy against the risks of inadequately treated ACS.

Hemoconcentration and increased blood viscosity may serve as drivers of pancreatic necrosis, resulting from pancreatic hypoperfusion [43]. Clinical targets for volume therapy in SAP include noninvasive clinical markers (e.g. mean arterial pressure [MAP], heart rate, urine output, skin mottling score, capillary refill time), invasive hemodynamic parameters (e.g. transpulmonary thermodilution) and laboratory values (e.g. lactate, hematocrit, BUN) [44–46] (Table 5). An elevated hematocrit at admission and failure to achieve a reduction of hematocrit within the first 24 h is associated with an adverse prognosis[46] (Table 4). BUN levels ≥20 mg/dL at admission have been linked to

Table 4
Risk factors of adverse prognosis in acute pancreatitis.

Parameters associated with increased risk of a severe disease course	
SIRS (≥2 criteria)	- Temperature <36 °C or >38 °C - HR >90/min - RR >20/min (or PaCO₂ <32 mmHg) - White blood count >12 G/L or <4 G/L (or >10% immature leukocytes)
Laboratory values	- Hematocrit ≥40% (women) / ≥44% (men) (or rising hematocrit) - Calcium <1,97 mmol/l on admission or within 48 h - Glucose >200 mg/dL - CRP >15 mg/dL within 48–72 h - BUN ≥20 mg/dL / Urea ≥42.8 mg/dL (or rising BUN) - Creatinine >ULN - LDH >350 U/L
Scoring systems	- BISAP ≥3 points - SOFA elevation ≥2 points - APACHE-II ≥8 points on admission or within first 72 h
Patient characteristics	- Age >55–60 years - BMI ≥25–30 kg/m² - Alcohol misuse - Altered mental status - Comorbid disease
Radiology findings	- Pleural effusions - Pulmonary infiltrates - Multiple or extensive peripancreatic fluid collections

Some of the most relevant parameters that are associated with an unfavorable disease course for initial risk assessment are listed. Within the scoring landscape, the Ranson criteria, the Acute Physiology and Chronic Health Evaluation II (APACHE II), the Simplified Acute Physiology Score (SAPS II), Sequential Organ Failure Assessment (SOFA), CT severity index (CTSI), and the Bedside Index of Severity in Acute Pancreatitis (BISAP) score are the most recommended. However, while the scores are helpful in excluding a severe disease course, they are of limited value in predicting a severe course (relatively good negative predictive value, moderate positive predictive value).
Abbreviations: BMI, body mass index; BUN, blood urea nitrogen; CRP, C-reactive protein; HR, heart rate; LDH, lactate dehydrogenase; RR, respiratory rate; SIRS, systemic inflammatory response syndrome; ULN, upper limit of normal.

progressive organ failure and mortality[47]. However, the specificity is low because an increase in BUN can be multifactorial (e.g., renal failure, increased protein catabolism or gastrointestinal bleeding).

After the first 24–48 h, the FR should be adapted as outlined earlier (Fig. 1). This reduction should be conducted under the guidance of close clinical and hemodynamic monitoring, with the objective of achieving defined rehydration goals[48]. These commonly comprise the extent of urinary output and clinical signs of hemodynamic stabilization such as reversal of tachycardia and hypotension as well as improvement of serum lactate. There are no reliable data on the correct amount and rate of fluid requirement for SAP after initial FR[49]. Moreover, no high-quality evidence on how to use invasive hemodynamic monitoring for guiding fluid management is available. However, the use of less invasive techniques to evaluate the fluid status in SAP (e.g., ultrasound) should further be evaluated [50,51].

3.2. Nutritional support

The historic concept of “pancreatic rest” (initiation of oral feeding only after resolution of abdominal pain and normalization of pancreatic enzymes), has been replaced by the concept of “early nutrition”. Nutrition within 24–72 h after admission reduces the incidence of bacterial translocation, thus, reducing systemic inflammation and maintaining gut integrity and gut microbiota composition[52]. Metaanalyses, comparing early and delayed (after 48 h) EN demonstrated benefits of early EN with regard to incidence of infections, organ failure and length of ICU stay [53,54]. However, there is insufficient evidence of a clear clinical benefit of early EN via a tube (as compared to the benefits of early oral feeding) [54,55]. The ESPEN guideline recommends initiation

of EN within 24–72 h of admission.

In non-ventilated, conscious patients, without nausea and vomiting, and no signs of severe ileus or gastrointestinal luminal obstruction an immediate trial of oral nutrition should be performed (Table 5)[56]. When oral nutrition is not tolerated or feasible, EN can be performed either via nasogastric, nasoduodenal or nasojejunal tubes. All of these tubes are safe and well-tolerated, however, the usual route should be nasogastric [57–59]. Nasojejunal tubes are particularly indicated in clinical situations of delayed gastric emptying or large-volume reflux (e. g., gastric outlet obstruction). Standard polymer feeding formulations should be used routinely. The higher costs associated with more expensive (semi)-elemental formulations do not appear to be justified by any proven benefits in terms of feeding tolerance and infections.

An initial energy requirement of 15–20 kcal/kg/d and protein requirement of 1.2–1.5 g/kg/d is recommended[58]. Total parental nutrition (TPN) should be considered only in clinical situations where oral or enteral feeding is not feasible or sufficient [55,60]. In patients with SAP and IAP of 15–20 mmHg, EN should be performed via naso-jejunal tubes, with a starting volume of 20 ml/h under continuous abdominal monitoring. In the presence of ACS, EN should be discontinued and TPN initiated[58].

3.3. Anti-infective strategies

The clinical course of SAP can deteriorate dramatically due to the occurrence of hospital-acquired infections, such as cholangitis, pneumonia, line-sepsis, bacteremia or later infection of pancreatic necrosis [20].

Approximately 10–20% of all patients with AP will develop necrosis involving both the pancreas and peripancreatic tissues. In approximately one-third of cases, the necrotic tissue becomes infected with bacteria or fungi[61]. The mortality rate associated with infected pancreatic necrosis is up to 20–30%, which is twice as high as in cases of sterile pancreatic necrosis[62]. Infection of necroses typically occur during weeks 2 to 4 of illness and are generally not the cause of deterioration in the early disease course[63]. Bacterial infections are monomicrobial in 60–87% of patients while polymicrobial in 10–40% and mostly caused by gram-negative anaerobes[64].

An infected necrosis is to be suspected if gas inclusions are seen in the area of pancreatic or peripancreatic collection in cross-sectional imaging, if the patient’s clinical condition deteriorates (e.g. fever, bacteremia, leukocytosis, procalcitonin increase, organ dysfunction) or in case of positive blood cultures[56]. CT- or EUS-guided fine-needle aspiration for gram stain and cultures is usually unnecessary and may cause secondary infection due to aspiration[3].

When infected necrosis is suspected, initiation of broad-spectrum intravenous antibiotics with sufficient penetration into pancreatic necrosis is recommended (Table 5). Antibiotics that meet this criterion are carbapenems, quinolones, metronidazole, and third- or higher-generation cephalosporins. Antifungal therapy should only be used for definitive fungal infections, which typically occur in patients with prolonged ICU stay, under antibiotic treatment, in case of indwelling catheters and TPN[56].

Current guidelines, with the exception of Japanese guidelines, do not recommend routine use of prophylactic antibiotic therapy in cases of predicted SAP or sterile necrosis [29,37–39,65–67]. Prophylactic antibiotic therapy does not reduce infection of necrosis but increases the risk of antibiotic multidrug resistance and fungal superinfection which ultimately worsens the prognosis[68]. It is noteworthy that adherence to these recommendations remains low. In a Dutch study[69], the majority of patients received antibiotics, typically administered too early in the disease course without a proven infection. Moreover, empirical antibiotics were inappropriate based on pancreatic cultures in half the cases.

The data on selective bowel decontamination in SAP is rather scarce. While older studies suggested some benefits, some studies hint towards an increased risk of fungal infects and, overall, the benefits of bowel

Table 5

Intensive care treatment of severe acute pancreatitis (SAP).

ICU management	Do's	Don'ts	Target values
Fluid management	- Vasopressors if hypotensive in euvoolemia - Neutral fluid balance if stable - Negative balance if signs of fluid overload - Fluid bolus of 5ml/kg/KG over 30 min if refractory hypotension - Prefer balanced solutions (e.g. Ringer's lactate)	- Fluid overload - Severe hypovolemia - Shock - Vasopressors without prior fluid resuscitation - Colloids (e.g., HAES)	- <i>Clinical</i> - HR <120/min, MAP 65–85 mmHg, UO >0.5 ml/kg/h, improvement of SMS, CRT <3 sec. - <i>Invasive hemodynamics</i> - Transpulmonary thermodilution (e.g. CCO normalization, ITBI 850–1000 mL/m²) - <i>Laboratory</i> - Lactate <2mmol/L, hematocrit↓, BUN↓ - Adjust MAP to IAP → Target: APP >60 mmHg (APP = MAP – IAP) - Adjust PEEP to IAP
Abdominal Compartment Syndrome (ACS)	- Measure IAP (indirectly via urinary bladder catheter) every 4 hours - Volume-reducing measures (e.g., diuretics, RRT, drainage of ascites or pleural effusion) - Treatment of paralytic ileus (e.g., laxatives, prokinetics, decompression catheter) - Adapt ventilation (PEEP, consider neuromuscular blockade) - Multidisciplinary discussion of decompressive laparotomy (early)	- Irregular MAP measurements - Fluid overload - Decompressive laparotomy without a trial of conservative management - EN in established ACS	
Nutritional support	- Early oral feeding if tolerated/feasible - If EN: NG tubes; in case of gastric outlet obstruction or reflux: NJ tubes - Standard formulations - EN in IAP↑ and open abdominal wall under abdominal surveillance - Adapt calories and protein to disease phase, BMI, high-volume external drains and dialysis	- Pancreatic rest - Malnutrition - Overfeeding in the initial phase - EN if oral feeding is feasible - TPN if EN is feasible - EN when general contraindications for EN exist (e.g., hemodynamic instability, intestinal obstruction or leakage)	- Initiation of EN within 24–72h after admission - Calories: initially 15–20 kcal/kg/d - Protein: initially 1.2–1.5 g/kg/d
Anti-infective strategies	- Suspect infection clinically and in imaging - Empiric broad-spectrum AIT with sufficient pancreatic penetration (e.g., carbapenems, third- or higher-generation cephalosporins) - PCT to guide initiation, continuation, discontinuation of AIT	- CT- or EUS-guided fine-needle aspiration - Prophylactic AIT - Empiric anti-fungal therapy - Selective bowel decontamination - Enteral probiotics	- Infected pancreatic necrosis: mostly monomicrobial, gram-negative anaerobes - Threshold PCT of 1.0 ng/mL to guide AIT
Imaging	- Abdominal ultrasound for the assessment of volemia status or complications (ascites, pleural effusions) - CT if suspicious of infected necrosis or complication - Consider chest radiograph for assessment of pleural effusions and infiltrates (typically left-sided) - Consider bedside EUS in patients difficult to transport to CT/MRI	- Early CT (<48h of presentation) for assessment of severity or complications	- Use serial abdominal ultrasounds for monitoring - Postpone CT if there are no diagnostic doubts

decontamination in several other critical illnesses is quite controversial [70–72]. In terms of antibiotic stewardship a general bowel decontamination or all SAP patients appears unjustified.

To avoid indiscriminate use of anti-infectives, procalcitonin testing has been demonstrated as a helpful tool. In a RCT, procalcitonin was used at admission, day 4 and day 7, and then weekly with a threshold of 1.0 ng/ml to guide the initiation, continuation and discontinuation of antibiotic therapy [73]. This approach reduced the likelihood of initiation and duration of antibiotic use without increasing infection rates.

4. Management of acute biliary pancreatitis (ABP)

4.1. Diagnosis and treatment of ABP

While most gallstones pass spontaneously into the duodenum, imaging is required to ascertain the presence of intra- or extrahepatic cholestasis. Non-invasive imaging (primarily ultrasound; alternatively CT or MRI) is typically preferred to determine further management. EUS can be also used primarily due to its high sensitivity. In unclear cases, MRCP or EUS clarify whether a stone obstructs the ampulla of Vater or common bile duct (CBD) while EUS showed superior accuracy for diagnosing CBD stones or sludge [24]. In critically ill patients, invasive EUS may be favored as transportation is not required and as, in case of an intubated patient, no MRI-compatible equipment is necessary.

Controversies exist regarding the indication (cholestasis alone vs. cholangitis) and timing (urgent vs. elective) of endoscopic retrograde cholangiopancreatography (ERCP). While previous studies suggested

ERCP within 24 h in patients with choledocholithiasis [74,75], recent evidence show that ERCP is only indicated in the presence of cholangitis or persistent choledocholithiasis [76] and that a time window of 72 h may suffice [77,78]. Hence, the routine use of urgent ERCP is discouraged in multiple guidelines [15]. Nevertheless, some national guidelines still recommend an ERCP within 24 h after admission in the case of cholangitis and within 72 h after symptom onset in choledocholithiasis [3,79]. Interestingly, there is no compelling evidence supporting that sphincterotomy reduces the risk of recurrent biliary events [80]. Moreover, the use of biliary plastic stents (PS) before cholecystectomy (CCY) remains unclear. Although a recent RCT showed no superiority in the PS group regarding recurrence of biliary events, patients with SAP were not included [81].

Taken together, in severe ABP, an increasing body of evidence indicates a more personalized approach regarding detection and clearance of impacted gallstones (Fig. 2).

4.2. Cholecystectomy in ABP

While CCY is clearly indicated, there is an ongoing debate regarding its timing [30]. On the one hand, postponing CCY may result in recurrent ABP, cholecystitis or cholangitis, even in patients with sphincterotomy. On the other hand, there is fear of peri- and postoperative complications [80,82]. In mild ABP, early CCY within 24 h after admission or at least during the same admission appeared beneficial [83–85]. Of note, severity grading is only established at 48 h after symptom onset – a timepoint at which CCY in mild ABP should already have been

performed. In moderate ABP, early CCY within 48 h was superior in one RCT[86] while a large cohort study of moderate and severe ABP revealed increased risk of morbidity and mortality after early CCY[87]. Predictors of mortality were presence of complication of ABP, higher American Society of Anesthesiologists (ASA) grades and older age[87]. However, in severe ABP, there is no evidence supporting early surgery. In a retrospective analysis, patients who received CCY six weeks after ABP onset had a better outcome than patients with earlier surgery[88] while another retrospective analysis in necrotizing ABP without peripancreatic fluid collection (PFC) revealed that CCY is best performed within eight weeks after discharge[80]. As appropriately designed studies in severe ABP are missing, postponing surgery until the pancreatitis resolves (i.e., no evidence of relevant PFC) appears to be a feasible approach [15,89] (Fig. 2).

5. Management of SAP complications

Local and vascular complications during or after an episode of SAP often necessitate endoscopic, percutaneous and/or angiographic intervention, and on rare occasions, even surgery (Table 6). Complications are mainly depicted by contrast-enhanced CT.

5.1. Local complications

Acute PFC (APFC) and acute necrotic collections (ANC) may develop early after symptom onset (typically 7–10 days) while pancreatic pseudocyst (PP) and walled-off necrosis (WON) usually develop later [1].

In terms of interventions the so-called “step-up approach” is well accepted [90–93]. The rule of thumb is “delay, drain, debride” emphasizing that interventions, if possible, should not be performed early and should be performed in the least invasive manner. APFC are usually

self-limiting and do not require drainage[94]. PP also frequently resolve spontaneously (especially diameter <60 mm)[95]. However, mature PP may require drainage if they are symptomatic (e.g., obstructive symptoms) or cause complications such as cholestasis, infection or bleeding. Contrast-enhanced CT or MRI helps to confirm the maturity of the PP wall, the approach (e.g. proximity to the GI tract), surrounding vascular structures (e.g., pseudoaneurysms) and signs of disconnected pancreatic duct syndrome (DPDS) [96,97]. MRI is more diagnostic than CT but associated with higher costs and increased transportation time in patients with SAP [96,98]. EUS may be used as an (invasive) alternative that can be performed at the bedside on the ICU. Draining PP should be primarily attempted endoscopically, typically transmurally by EUS[99]. When a PP communicates with the main pancreatic duct (MPD) or when there is an evident MPD stricture, ERCP-guided transpapillary stenting of the MPD can be discussed[100]. However, additional transpapillary stenting after EUS-guided drainage was not beneficial in a retrospective study[101]. In case of PP-induced cholestasis, ERCP-guided biliary stenting should be combined with EUS-guided PP drainage. If EUS-guided drainage is not possible or not sufficient (e.g., PP extending into the pelvis), percutaneous approaches (ultrasound- or CT-guided) are possible alternatives[102] while surgical approaches usually remain the last resort [99,103,104]. Recent studies revealed that EUS-guided PFC drainage is, compared to percutaneous drainage, associated with higher clinical success, lower morbidity and mortality (e.g., less reinterventions, shorter hospital stay), higher patient comfort (e.g., no need of external drain) and lower risk of pancreato-cutaneous fistula formation (more details in the following chapter) [105–109]. PP usually resolve 4–6 weeks after endoscopic stent placement. In case of complete resolution and when there are no signs of DPDS, the stents are removed endoscopically. Otherwise, LAMS are replaced with PS. Specifics on ANC and WON management are discussed in the following chapter (Fig. 3).

Table 6

Common complications after severe acute pancreatitis and their typical onset, diagnostic approach and interventional management.

Complication	Onset	Diagnostic approach	Interventional management
Local			
Acute peripancreatic fluid collections (APFC)	Early (typically 1–2 wk)	US > CT (alt.: MRI)	- Usually self-limiting. - When complicated, discuss EUS-guided vs. percutaneous drainage.
Acute necrotic collections (ANC)	Early (typically after day 7–10)	CT (alt.: MRI) > US	- Empiric AIT with pancreatic penetration - Discuss no intervention vs. early or late intervention (prefer waiting in clinical stability) - Discuss mode of intervention (EUS > percutaneous > surgical)
Pancreatic pseudocyst (PP)	Later (>3–4 wk)	CT (alt.: MRI) > US (discuss MRCP for interventional planning or primary EUS for ICU patients difficult to transport)	- Drain if symptomatic or causing complications. - Mode of intervention: Endoscopy (EUS, alternatively ERCP) > percutaneous > surgical - Non-endoscopic approach reserved for PP not amenable to endoscopy.
Walled-off necrosis (WON)	Later (>3–4 wk)	CT (alt.: MRI) > US (discuss MRCP for interventional planning or primary EUS for ICU patients difficult to transport)	- Discuss indication of drainage (typically infected necrosis). - Mode of intervention: EUS > percutaneous > surgical. - Evaluate need of consecutive on-demand necrosectomy (alternatively: upfront necrosectomy). - In large necroses, discuss combined necrosectomy using luminal and percutaneous (VARD) approach. - Non-endoscopic approach reserved for PP not amenable to endoscopy (extrapancreatic necrosis)
Vascular			
Splanchnic vein thrombosis	Early (<4 wk)	CT or MRI > US	- Discuss anticoagulation (stronger indication with more extensive thrombosis).
Pseudoaneurysm	Early and late	CT or MRI	- Discuss angiography in case of severe complications.
Abdominal compartment syndrome	Early (<4 wk)	IAP measurement (typically indirectly via urinary bladder catheter)	- Angiographic coiling. - Conservative measures of reducing IAP and according adaptation of MAP and PEEP. - Discuss decompressive laparotomy early.

The most common complications with the typically preferred diagnostic approach as well as the typically preferred management measures and their tendential prioritization are given. The use of surgical approaches is only mentioned in instances where they do not represent the last resort.

Abbreviations: AIT, anti-infective treatment; alt., alternatively; CT, computed tomography; EUS, endoscopic ultrasound; ERCP, endoscopic retrograde cholangiopancreatography; IAP, intraabdominal pressure; MAP, mean arterial pressure; MRCP, magnetic resonance cholangiopancreatography; MRI, magnetic resonance imaging; PEEP, positive end-expiratory pressure; VARD, video-assisted retroperitoneal drainage; wk, week.

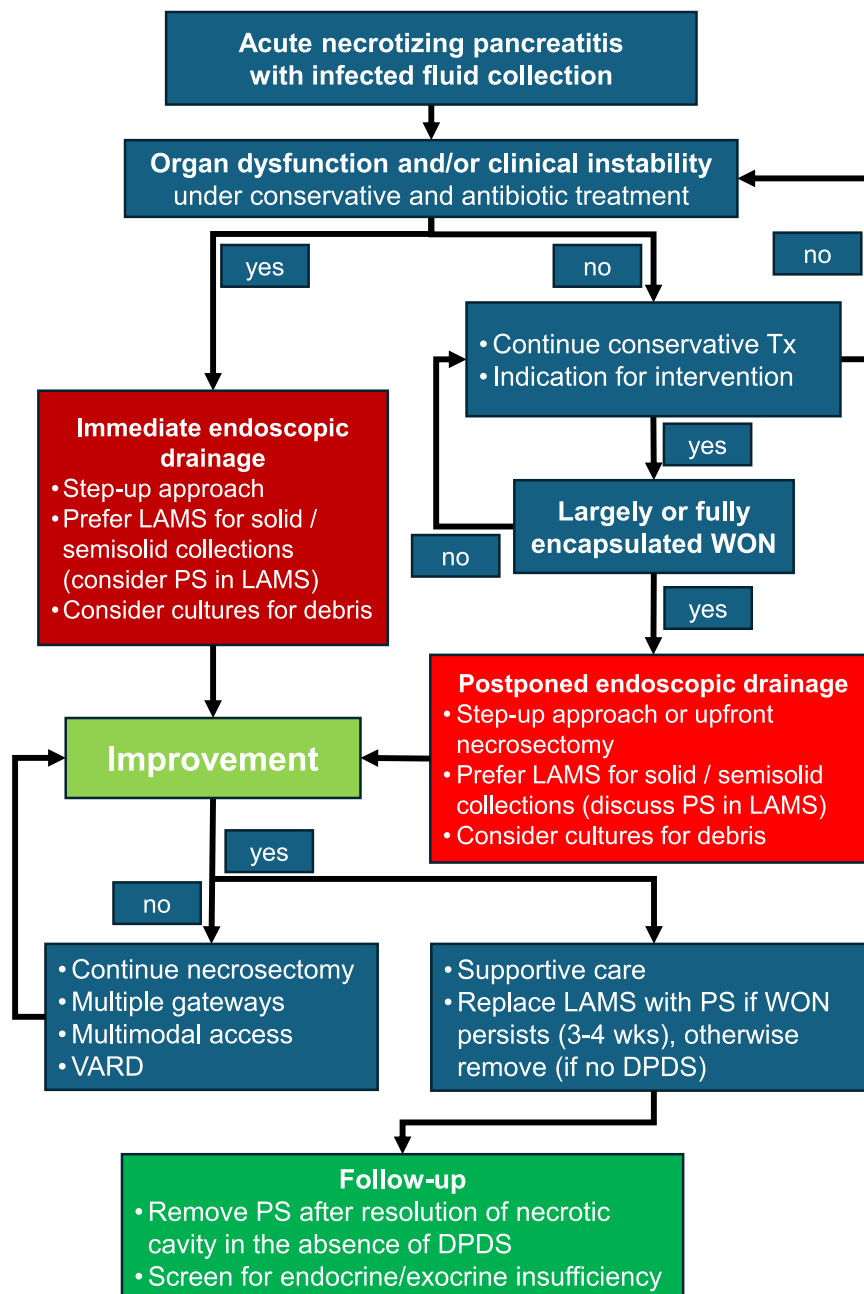

Fig. 3. Interventional management of acute necrotizing pancreatitis.

The typical interventional measures of acute necrotizing pancreatitis are depicted in form of a clinical-decision based algorithm. Ideally, the decisions should be made in a multidisciplinary setting. Abbreviations: DPDS, disconnected pancreatic duct syndrome; LAMS, lumen-apposing metal stent; PS, plastic stent (typically double-pigtail stents); Tx, treatment; VARD, video-assisted retroperitoneal drainage; WON, walled-off necrosis.

5.2. Vascular complications

Thrombosis can affect the portal, splenic, and/or mesenteric veins in up to 24% of cases [110]. While effective treatment of AP may lead to spontaneous resolution of the thrombosis, the impact of anticoagulation is unclear [111]. Given the scarce evidence, anticoagulation in more extensive thrombosis may be discussed. Chronic thrombosis can result in collateralization and sequelae of (left-sided) portal hypertension [112, 113]. In case of severe complications of thrombosis, multidisciplinary discussion regarding angiographic intervention should occur [111, 114].

Pseudoaneurysms of peripancreatic vessels occur less commonly (but as many as 6.4% in necrotizing AP [115]) and can result in life-threatening hemorrhage. The primary treatment approach is angiographic coil embolization.

6. Management of acute necrotizing pancreatitis (ANP)

6.1. Approach to ANP

The interventional management of pancreatic and peripancreatic necrosis has significantly evolved after the demonstration of the feasibility of an endoscopic transgastric necrosectomy in 2009 [116]. The PANTER trial [90] showed that open surgery was inferior to a surgical step-up approach with percutaneous drainage first followed by on-demand video-assisted retroperitoneal drainage (VARD) and necrosectomy: Risk of major complications or death was reduced in the step-up approach group (69% vs. 40%). Encouraged by these results, the TENSION trial [92] compared this surgical minimally invasive approach with an endoscopic step-up approach including an EUS-guided

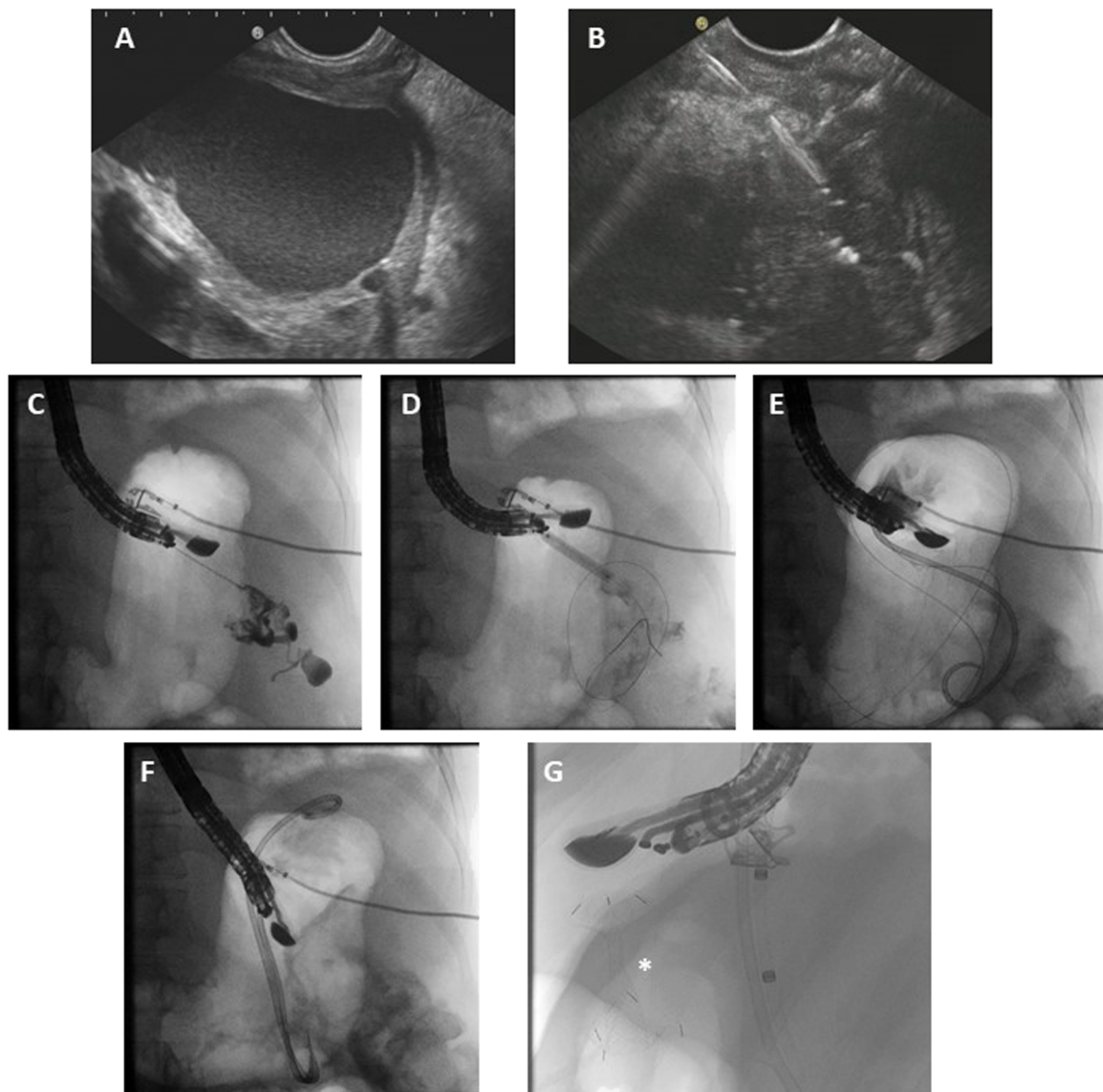

Fig. 4. Endoscopic transmural drainage of a pancreatic fluid collection.

Pancreatic fluid collections (PFC) can be drained endoscopically either using double-pigtail plastic stents or lumen-apposing metal stents (LAMS) that connect the gastric lumen with the PFC. This example shows the technique of transgastric drainage using two double pigtail stents. A) View of a walled-off necrosis (WON) with a longitudinal endosonography (EUS) scanner. B) EUS-guided puncture of the WON with a 19 G needle. C-D) Fluoroscopic view of the puncture: First, contrast fluid is applied through the needle into the WON to verify the successful transmural access to the WON. Next, a guidewire is inserted through the needle into the WON (C). Next, a dilation balloon is inserted over the guidewire into the WON to dilate the transmural access (D). Here, a sequential dilation (first 4 mm with a smaller dilation balloon, then dilation up to 18 mm with a larger dilation balloon) was used. E-F) Two double-pigtail plastic stents are inserted over the guidewire through the dilated access into the WON. G) Adjacent to the new transmural drainage is a LAMS (marked with “*”) that connects another WON, that is not connected with the WON that was drained using the plastic stents. This exemplifies that sometimes multi-site endoscopic drainage is necessary for extensive necrotizing pancreatitis.

transluminal drainage followed by an on-demand endoscopic necrosectomy: While major complications or death did not differ, the rate of pancreatic fistula (5% vs. 32%) and hospital stay (53 vs. 69 days) favoured the endoscopic approach. These results were also confirmed by the long-term results of this trial after seven years of randomization (ExTENSION[93]) leading to the implementation of the endoscopic step-up approach as standard intervention for infected necrotizing pancreatitis by several guidelines [67,117]. Further studies highlighted the benefits of the endoscopic approach with regard to major complications, costs and quality of life [118,119]. Despite these convincing data, there are still considerations for surgery including failure of endoscopic or percutaneous interventions as well as emergency conditions such as ACS.

The treatment of extrapancreatic necrosis without communication to

a transluminal access may require a (multisite) transabdominal drainage with a large-diameter drain followed by dilations and transabdominal necrosectomy. The necrosectomy may be facilitated by endoscopic view.

6.2. Timing of interventions

Usually, it is recommended to wait until an infected pancreatic or peripancreatic necrosis has become encapsulated (WON) (Fig. 2) [3]. This encapsulation often takes 3–4 weeks to develop but a clinical deterioration with multiorgan dysfunction will often require intervention if conservative treatment fails. The decision for or against an interventional treatment, in particular when an encapsulation of the necrosis has not fully developed, should be based on a multidisciplinary team including gastroenterologists, endoscopists, intensivists, surgeons

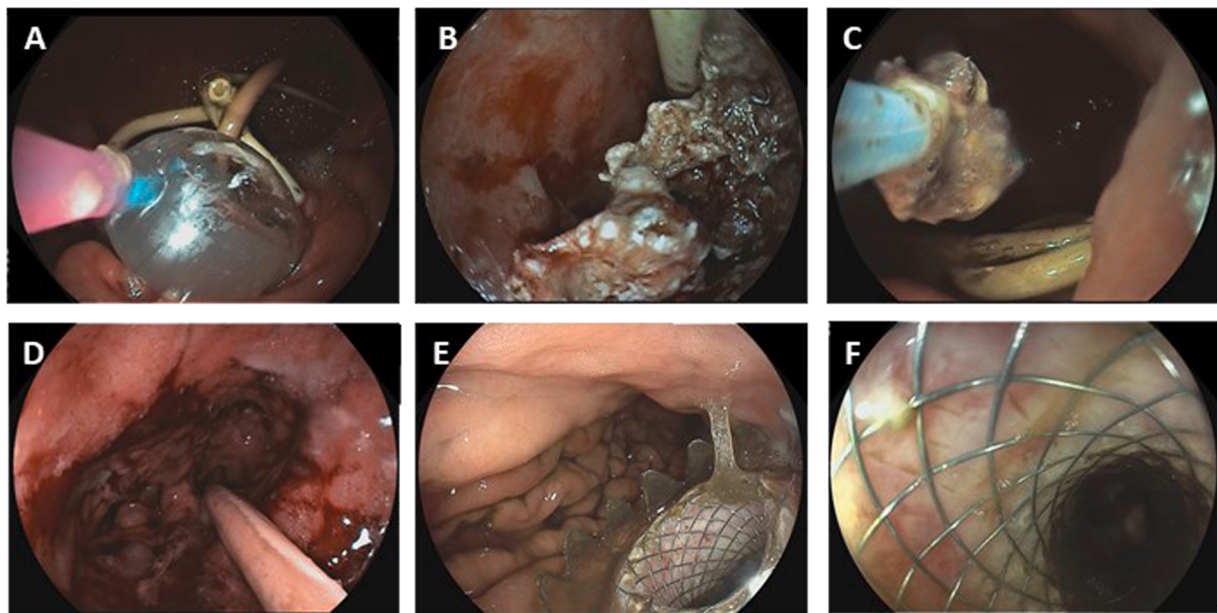

Fig. 5. Endoscopic transmural necrosectomy of a pancreatic walled-off necrosis.

Walled-off necroses (WON) as a sequelae of necrotizing pancreatitis can be drained endoscopically through the stomach or the duodenum. After the transmural access is secured, the WON can be entered with the endoscope and multiple tools can be inserted through the endoscope's working channel into the WON to perform necrosectomy. A). Transgastric drainage of a WON with 3 double-pigtail plastic stents. The access is dilated with a dilation balloon to allow entrance with the endoscope into the WON. B) Necrotic material in the WON. C) Removal of necrotic material with snares (that are usually used for endoscopic polypectomy). Other tools may also be used. D) Clearance of the wound from necrotic material. E) Alternative approach to a WON with a lumen-apposing metal stent (LAMS). F) a LAMS allows intubation of the WON with the endoscope without prior dilation.

and radiologists. In general, indication for intervention are infected necrosis or symptomatic collections (see above). The POINTER trial [120] compared immediate endoscopic drainage (followed by on-demand necrosectomy) with postponed drainage after largely or fully encapsulation of the necrosis or clinical deterioration or lack of improvement: While complications or death did not differ, there were more interventions (4.4 vs. 2.6) in the immediate group. Interestingly, 39% in the postponed group did not require endoscopic intervention and could be treated conservatively with antibiotics although there was indication for intervention at randomization. Hence, immediate intervention in clinically stable patients is not recommended (Fig. 3). The DESTIN trial [121] compared endoscopic upfront necrosectomy (EUS-guided drainage with a lumen-apposing metal stent (LAMS) followed by same-session necrosectomy) with the endoscopic step-up approach (LAMS first and additional drainage or necrosectomy after 72 h if there was no clinical improvement): While mortality or disease- and procedure-related adverse events were comparable, the number of interventions was lower in the upfront group (IQR 0–1 compared to IQR 1–4). Thus, the upfront necrosectomy approach is a feasible alternative to the step-up approach in stabilized ANP.

6.3. Techniques of endoscopic drainage

Several technical improvements of the endoscopic approach have been made. Classically, a transluminal drainage was performed by an EUS-guided fine-needle puncture, guidewire-insertion, dilation and/or cystotome electrocauterization and implementation of at least two double-pigtail PS under fluoroscopic guidance (Fig. 4). LAMS with an electrocautery device for direct EUS-guided puncture and stent insertion simplified and accelerated drainage (Figs. 4 and 5). After drainage (and possibly dilation of the transmural tract into the WON), the endoscope is intubated into the necrosis and multiple tools are used to perform

necrosectomy.

While single-center RCTs or retrospective cohort studies indicated a superiority of LAMS in treatment efficacy [122,123], another RCT showed no difference in number of procedures, treatment success or adverse events [124]. Although procedure time was shorter with LAMS (15 vs. 40 min), there was a remarkable number of bleeding events and stent overgrowth if the LAMS was placed for more than three weeks. This observation led to the recommendation to remove a LAMS after 3–4 weeks (Fig. 3). Additional RCTs during the recent years [109,125] confirmed these results and showed that the use of LAMS, compared to double-pigtail PS, did not reduce the need for necrosectomy [126]. Additional double-pigtail PS through the LAMS prevent LAMS occlusion and secondary infection but do not reduce bleeding risk [127,128]. Therefore, LAMS is equal compared to PS regarding efficacy and complications when the LAMS is removed not later than 3–4 weeks. However, it should be taken into consideration that procedure time and complexity is reduced and a LAMS can be placed without fluoroscopy, e. g. as bedside intervention in the ICU. Moreover, a LAMS should be preferred if additional necrosectomies are foreseeable (solid or semisolid necrotic tissue) as this large-diameter access to the necrotic cavity facilitates the removal of debris (Fig. 5).

After transmural endoscopic drainage, one RCT suggested leaving double-pigtail PS in situ as it appeared to lower the risk of recurrent PFC without any long-term complications [129] while another RCT did not show a benefit of PS placement after LAMS removal [130]. A recent meta-analysis favoured leaving long-term PS in situ [131].

Unanswered questions include the use of multiple transluminal gateways [132] or multimodal access (transluminal and percutaneous) [133], the need of a complete or partial necrosectomy, the use of hydrogen peroxide [134] or proton pump inhibitors [135], endoscopic vacuum therapy [136] or a rotating resection and suction device [137] as well as cost-effectiveness of LAMS vs. PS therapy [138].

Authorship statement

Conceptualization: KH, AK

Drafting of the manuscript: all authors

Critical revision of the manuscript for important intellectual content: all authors

Declaration of competing interest

The authors declare that they have no known competing financial interests or personal relationships that could have appeared to influence the work reported in this paper.

References

- [1] Banks PA, Bollen TL, Dervenis C, et al. Classification of acute pancreatitis–2012: revision of the Atlanta classification and definitions by international consensus. *Gut* 2013;62:102–11.
- [2] Muniraj T, Dang S, Pitchumoni CS. PANCREATITIS OR NOT?–Elevated lipase and amylase in ICU patients. *J Crit Care* 2015;30:1370–5.
- [3] Tenner S, Vege SS, Sheth SG, et al. American College of Gastroenterology Guidelines: management of Acute pancreatitis. *Am J Gastroenterol* 2024;119: 419–37.
- [4] Lippi G, Valentino M, Cervellin G. Laboratory diagnosis of acute pancreatitis: in search of the Holy Grail. *Crit Rev Clin Lab Sci* 2012;49:18–31.
- [5] Lankisch PG, Apte M, Banks PA. Acute pancreatitis. *Lancet* 2015;386:85–96.
- [6] Di Martino M, Van Laarhoven S, Ielpo B, et al. Systematic review and meta-analysis of fluid therapy protocols in acute pancreatitis: type, rate and route. *HPB (Oxford)* 2021;23:1629–38.
- [7] Zhou S, Buitrago C, Foong A, et al. Comprehensive meta-analysis of randomized controlled trials of Lactated Ringer's versus Normal Saline for acute pancreatitis. *Pancreatology* 2021;21:1405–10.
- [8] de-Madaria E, Buxbaum JL, Maisonneuve P, et al. Aggressive or moderate fluid resuscitation in acute pancreatitis. *N Engl J Med* 2022;387:989–1000.
- [9] Guilbert L, de-Madaria E. Web exclusive. *Annals for hospitalists inpatient notes - fluid resuscitation for noncritically ill patients with acute pancreatitis*. *Ann Intern Med* 2023;176:eM230792.
- [10] Cai W, Liu F, Wen Y, et al. Pain management in acute pancreatitis: a systematic review and meta-analysis of randomised controlled trials. *Front Med (Lausanne)* 2021;8:782151.
- [11] Peiró AM, Martínez J, Martínez E, et al. Efficacy and tolerance of metamizole versus morphine for acute pancreatitis pain. *Pancreatology* 2008;8:25–9.
- [12] Huang Z, Ma X, Xia X, et al. Prevention of severe acute pancreatitis with cyclooxygenase-2 inhibitors: a randomized controlled clinical trial. *Am J Gastroenterol* 2020;115:473–80.
- [13] Thavanesan N, White S, Lee S, et al. Analgesia in the initial management of acute pancreatitis: a systematic review and meta-analysis of randomised controlled trials. *World J Surg* 2022;46:878–90.
- [14] Jabaudon M, Genevriev A, Jaber S, et al. Thoracic epidural analgesia in intensive care unit patients with acute pancreatitis: the EPIPAN multicenter randomized controlled trial. *Crit Care* 2023;27:213.
- [15] Trikidanathan G, Yazici C, Evans Phillips A, et al. Diagnosis and management of acute pancreatitis. *Gastroenterology* 2024.
- [16] Larino-Noia J, Lindkvist B, Iglesias-García J, et al. Early and/or immediately full caloric diet versus standard refeeding in mild acute pancreatitis: a randomized open-label trial. *Pancreatology* 2014;14:167–73.
- [17] Liang XY, Wu XA, Tian Y, et al. Effects of early versus delayed feeding in patients with acute pancreatitis: a systematic review and meta-analysis. *J Clin Gastroenterol* 2024;58:522–30.
- [18] Moraes JM, Felga GE, Chebli LA, et al. A full solid diet as the initial meal in mild acute pancreatitis is safe and result in a shorter length of hospitalization: results from a prospective, randomized, controlled, double-blind clinical trial. *J Clin Gastroenterol* 2010;44:517–22.
- [19] Forsmark CE, Vege SS, Wilcox CM. Acute pancreatitis. *N Engl J Med* 2016;375: 1972–81.
- [20] Boxhoorn L, Voermans RP, Bouwense SA, et al. Acute pancreatitis. *Lancet* 2020; 396:726–34.
- [21] Lévy P, Boruchowicz A, Hastier P, et al. Diagnostic criteria in predicting a biliary origin of acute pancreatitis in the era of endoscopic ultrasound: multicentre prospective evaluation of 213 patients. *Pancreatology* 2005;5:450–6.
- [22] Tenner S, Dubner H, Steinberg W. Predicting gallstone pancreatitis with laboratory parameters: a meta-analysis. *Am J Gastroenterol* 1994;89:1863–6.
- [23] Signoretti M, Baccini F, Picciocchi M, et al. Repeated transabdominal ultrasonography is a simple and accurate strategy to diagnose a biliary etiology of acute pancreatitis. *Pancreas* 2014;43:1106–10.
- [24] Wan J, Ouyang Y, Yu C, et al. Comparison of EUS with MRCP in idiopathic acute pancreatitis: a systematic review and meta-analysis. *Gastrointest Endosc* 2018;87: 1180–8. e9.
- [25] Umans DS, Timmerhuis HC, Anten MGF, et al. Prospective multicentre study of indications for surgery in patients with idiopathic acute pancreatitis following endoscopic ultrasonography (PICUS). *Br J Surg* 2023;110:1877–82.
- [26] Umans DS, Rangkuti CK, Sperna Weiland CJ, et al. Endoscopic ultrasonography can detect a cause in the majority of patients with idiopathic acute pancreatitis: a systematic review and meta-analysis. *Endoscopy* 2020;52:955–64.
- [27] Roberts SE, Morrison-Rees S, John A, et al. The incidence and aetiology of acute pancreatitis across Europe. *Pancreatology* 2017;17:155–65.
- [28] IAP. APA evidence-based guidelines for the management of acute pancreatitis. *Pancreatology* 2013;13:e1–15.
- [29] Leppäniemi A, Tolonen M, Tarasconi A, et al. 2019 WSES guidelines for the management of severe acute pancreatitis. *World J Emerg Surg* 2019;14:27.
- [30] Mederos MA, Reber HA, Girgis MD. Acute pancreatitis: a review. *Jama* 2021;325: 382–90.
- [31] Iannuzzi JP, King JA, Leong JH, et al. Global incidence of acute pancreatitis is increasing over time: a systematic review and meta-analysis. *Gastroenterology* 2022;162:122–34.
- [32] Cho JH, Kim TN, Chung HH, et al. Comparison of scoring systems in predicting the severity of acute pancreatitis. *World J Gastroenterol* 2015;21:2387–94.
- [33] Gurusamy KS, Debray TPA, Rompianesi G. Prognostic models for predicting the severity and mortality in people with acute pancreatitis. *Cochrane Database Syst Rev* 2018;(5):CD013026. <https://doi.org/10.1002/14651858.2018.May.9CD013026>. eCollection 2018.
- [34] Komara NL, Paragomi P, Greer PJ, et al. Severe acute pancreatitis: capillary permeability model linking systemic inflammation to multiorgan failure. *Am J Physiol Gastrointest Liver Physiol* 2020;319:G573–83.
- [35] Singh P, Garg PK. Pathophysiological mechanisms in acute pancreatitis: current understanding. *Indian J Gastroenterol* 2016;35:153–66.
- [36] Yegneswaran B, Kostis JB, Pitchumoni CS. Cardiovascular manifestations of acute pancreatitis. *J Crit Care* 2011;26:225. e11–8.
- [37] Crockett SD, Wani S, Gardner TB, et al. American Gastroenterological Association Institute Guideline on initial management of acute pancreatitis. *Gastroenterology* 2018;154:1096–101.
- [38] Tenner S, Baillie J, DeWitt J, et al. American College of Gastroenterology guideline: management of acute pancreatitis. *Am J Gastroenterol* 2013;108: 1400–15. 1416.
- [39] Beyer G, Hofmeister A, Michl P, et al. S3 Guideline Pancreatitis prepared by the German Society of Gastroenterology, digestions and metabolism (DGVS). *Z Gastroenterol* 2022;60:419–521.
- [40] Lee PJ, Papachristou GI. New insights into acute pancreatitis. *Nat Rev Gastroenterol Hepatol* 2019;16:479–96.
- [41] Zarnescu NO, Dumitrascu I, Zarnescu EC, et al. Abdominal compartment syndrome in acute pancreatitis: a narrative review. *Diagnostics (Basel)* 2022;13.
- [42] Nasa P, Chanchalani G, Juneja D, et al. Surgical decompression for the management of abdominal compartment syndrome with severe acute pancreatitis: a narrative review. *World J Gastrointest Surg* 2023;15:1879–91.
- [43] de-Madaria E, Banks PA, Moya-Hoyo N, et al. Early factors associated with fluid sequestration and outcomes of patients with acute pancreatitis. *Clin Gastroenterol Hepatol* 2014;12:997–1002.
- [44] Hariri G, Joffre J, Leblanc G, et al. Narrative review: clinical assessment of peripheral tissue perfusion in septic shock. *Ann Intens Care* 2019;9:37.
- [45] Huber W, Umgelter A, Reindl W, et al. Volume assessment in patients with necrotizing pancreatitis: a comparison of intrathoracic blood volume index, central venous pressure, and hematocrit, and their correlation to cardiac index and extravascular lung water index. *Crit Care Med* 2008;36:2348–54.
- [46] Koutroumpakis E, Wu BU, Bakker OJ, et al. Admission Hematocrit and rise in blood urea nitrogen at 24 h outperform other laboratory markers in predicting persistent organ failure and pancreatic necrosis in acute pancreatitis: a Post Hoc analysis of three large prospective databases. *Am J Gastroenterol* 2015;110: 1707–16.
- [47] Wu BU, Bakker OJ, Papachristou GI, et al. Blood urea nitrogen in the early assessment of acute pancreatitis: an international validation study. *Arch Intern Med* 2011;171:669–76.
- [48] Strand K, Moller JH. Fluid treatment in acute pancreatitis: a careful balancing act. *Br J Surg* 2023;110:880–2.
- [49] Crosignani A, Spina S, Marrazzo F, et al. Intravenous fluid therapy in patients with severe acute pancreatitis admitted to the intensive care unit: a narrative review. *Ann Intensive Care* 2022;12:98.
- [50] Furtado S, Reis L. Inferior vena cava evaluation in fluid therapy decision making in intensive care: practical implications. *Rev Bras Ter Intensiva* 2019;31:240–7.
- [51] Lee CW, Kory PD, Arntfield RT. Development of a fluid resuscitation protocol using inferior vena cava and lung ultrasound. *J Crit Care* 2016;31:96–100.
- [52] Petrov MS, Windsor JA. Nutritional management of acute pancreatitis: the concept of 'gut rousing'. *Curr Opin Clin Nutr Metab Care* 2013;16:557–63.
- [53] Qi D, Yu B, Huang J, et al. Meta-analysis of early enteral nutrition provided within 24 H of admission on clinical outcomes in acute pancreatitis. *JPEN J Parenter Enteral Nutr* 2018;42:1139–47.
- [54] Fuentes Padilla P, Martinez G, Vernooij RW, et al. Early enteral nutrition (within 48 h) versus delayed enteral nutrition (after 48 h) with or without supplemental parenteral nutrition in critically ill adults. *Cochrane Database Syst Rev* 2019; 2019.
- [55] Bakker OJ, van Brunschot S, van Santvoort HC, et al. Early versus on-demand nasogastric tube feeding in acute pancreatitis. *N Engl J Med* 2014;371:1983–93.
- [56] Baron TH, DiMaio CJ, Wang AY, et al. American Gastroenterological Association Clinical practice update: management of pancreatic necrosis. *Gastroenterology* 2020;158:67–75. e1.
- [57] Dutta AK, Goel A, Kirubakaran R, et al. Nasogastric versus nasojejunal tube feeding for severe acute pancreatitis. *Cochran Datab Syst Rev* 2020;3:CD010582.

- [58] Arvanitakis M, Ockenga J, Bezmarevic M, et al. ESPEN guideline on clinical nutrition in acute and chronic pancreatitis. *Clin Nutr* 2020;39:612–31.
- [59] Chang YS, Fu HQ, Xiao YM, et al. Nasogastric or nasojejunal feeding in predicted severe acute pancreatitis: a meta-analysis. *Crit Care* 2013;17:R118.
- [60] Petrov MS, van Santvoort HC, Besselink MG, et al. Enteral nutrition and the risk of mortality and infectious complications in patients with severe acute pancreatitis: a meta-analysis of randomized trials. *Arch Surg* 2008;143:1111–7.
- [61] Banks PA, Bollen TL, Dervenis C, et al. Classification of acute pancreatitis–2012: revision of the Atlanta classification and definitions by international consensus. *Gut* 2013;62:102–11.
- [62] Trikidanathan G, Wolbrink DRJ, van Santvoort HC, et al. Current concepts in severe acute and necrotizing pancreatitis: an evidence-based approach. *Gastroenterology* 2019;156:1994–2007. e3.
- [63] Besselink MG, van Santvoort HC, Boermeester MA, et al. Timing and impact of infections in acute pancreatitis. *Br J Surg* 2009;96:267–73.
- [64] Raty S, Sand J, Nordback I. Difference in microbes contaminating pancreatic necrosis in biliary and alcoholic pancreatitis. *Int J Pancreatol* 1998;24:187–91.
- [65] Working Group IAPAAPAG. IAP/APA evidence-based guidelines for the management of acute pancreatitis. *Pancreatology* 2013;13:e1–15.
- [66] Takada T, Isaji S, Mayumi T, et al. JPN clinical practice guidelines 2021 with easy-to-understand explanations for the management of acute pancreatitis. *J Hepatobiliary Pancreat Sci* 2022;29:1057–83.
- [67] Arvanitakis M, Dumonceau JM, Albert J, et al. Endoscopic management of acute necrotizing pancreatitis: European Society of Gastrointestinal Endoscopy (ESGE) evidence-based multidisciplinary guidelines. *Endoscopy* 2018;50:524–46.
- [68] Bai Y, Gao J, Zou DW, et al. Prophylactic antibiotics cannot reduce infected pancreatic necrosis and mortality in acute necrotizing pancreatitis: evidence from a meta-analysis of randomized controlled trials. *Am J Gastroenterol* 2008;103:104–10.
- [69] Timmerhuis HC, van den Berg FF, Noorda PC, et al. Overuse and misuse of antibiotics and the clinical consequence in necrotizing pancreatitis: an observational multicenter study. *Ann Surg* 2023;278:e812–9.
- [70] Daneman N, Sarwar S, Fowler RA, et al. Effect of selective decontamination on antimicrobial resistance in intensive care units: a systematic review and meta-analysis. *Lancet Infect Dis* 2013;13:328–41.
- [71] Luiten EJ, Hop WC, Lange JF, et al. Controlled clinical trial of selective decontamination for the treatment of severe acute pancreatitis. *Ann Surg* 1995;222:57–65.
- [72] Schwender BJ, Gordon SR, Gardner TB. Risk factors for the development of intra-abdominal fungal infections in acute pancreatitis. *Pancreas* 2015;44:805–7.
- [73] Siriwardena AK, Jegatheeswaran S, Mason JM, et al. A procalcitonin-based algorithm to guide antibiotic use in patients with acute pancreatitis (PROCAP): a single-centre, patient-blinded, randomised controlled trial. *Lancet Gastroenterol Hepatol* 2022;7:913–21.
- [74] ST Fan, Lai EC, Mok FP, et al. Early treatment of acute biliary pancreatitis by endoscopic papillotomy. *N Engl J Med* 1993;328:228–32.
- [75] van Santvoort HC, Besselink MG, de Vries AC, et al. Early endoscopic retrograde cholangiopancreatography in predicted severe acute biliary pancreatitis: a prospective multicenter study. *Ann Surg* 2009;250:68–75.
- [76] Schepers NJ, Hallensleben ND, Besselink MG, et al. Urgent endoscopic retrograde cholangiopancreatography with sphincterotomy versus conservative treatment in predicted severe acute gallstone pancreatitis (APEC): a multicentre randomised controlled trial. *Lancet* 2020;396:167–76.
- [77] Hallensleben ND, Stassen PMC, Schepers NJ, et al. Patient selection for urgent endoscopic retrograde cholangiopancreatography by endoscopic ultrasound in predicted severe acute biliary pancreatitis (APEC-2): a multicentre prospective study. *Gut* 2023;72:1534–42.
- [78] Tse F, Yuan Y. Early routine endoscopic retrograde cholangiopancreatography strategy versus early conservative management strategy in acute gallstone pancreatitis. *Cochrane Database Syst Rev* 2012;Cd009779.
- [79] Gutt C, Jenssen C, Barreiros AP, et al. Updated S3-guideline for prophylaxis, diagnosis and treatment of gallstones. German Society for Digestive and Metabolic Diseases (DGVS) and German Society for surgery of the alimentary tract (DGAV) - AWMF registry 021/008. *Z Gastroenterol* 2018;56:912–66.
- [80] Hallensleben ND, Timmerhuis HC, Hollemans RA, et al. Optimal timing of cholecystectomy after necrotizing biliary pancreatitis. *Gut* 2022;71:974–82.
- [81] Sasani A, Mandavdhare HS, Sharma V, et al. Role of biliary stent in recurrence of biliary stones and complications after stone clearance in patients awaiting cholecystectomy: a randomized trial. *Am J Gastroenterol* 2023;118:1864–70.
- [82] Hernandez V, Pascual I, Almela P, et al. Recurrence of acute gallstone pancreatitis and relationship with cholecystectomy or endoscopic sphincterotomy. *Am J Gastroenterol* 2004;99:2417–23.
- [83] Mueck KM, Wei S, Pedroza C, et al. Gallstone pancreatitis: admission versus normal cholecystectomy—a randomized trial (Gallstone PANC Trial). *Ann Surg* 2019;270:519–27.
- [84] Dubina ED, de Virgilio C, Simms ER, et al. Association of early vs delayed cholecystectomy for mild gallstone pancreatitis with perioperative outcomes. *JAMA Surg* 2018;153:1057–9.
- [85] da Costa DW, Bouwense SA, Schepers NJ, et al. Same-admission versus interval cholecystectomy for mild gallstone pancreatitis (PONCHO): a multicentre randomised controlled trial. *Lancet* 2015;386:1261–8.
- [86] Davoodabadi A, Beigmohammadi E, Gilasi H, et al. Optimizing cholecystectomy time in moderate acute biliary pancreatitis: a randomized clinical trial study. *Heliyon* 2020;6:e03388.
- [87] Di Martino M, Ielpo B, Pata F, et al. Timing of cholecystectomy after moderate and severe acute biliary pancreatitis. *JAMA Surg* 2023;158:e233660. e233660.
- [88] Wilson CT, de Moya MA. Cholecystectomy for acute gallstone pancreatitis: early vs delayed approach. *Scand J Surg* 2010;99:81–5.
- [89] da Costa DW, Schepers NJ, Rönkens TE, et al. Endoscopic sphincterotomy and cholecystectomy in acute biliary pancreatitis. *Surgeon* 2016;14:99–108.
- [90] van Santvoort HC, Besselink MG, Bakker OJ, et al. A step-up approach or open necrosectomy for necrotizing pancreatitis. *N Engl J Med* 2010;362:1491–502.
- [91] Hollemans RA, Bakker OJ, Boermeester MA, et al. Superiority of step-up approach vs open necrosectomy in long-term follow-up of patients with necrotizing pancreatitis. *Gastroenterology* 2019;156:1016–26.
- [92] van Brunschot S, van Grinsven J, van Santvoort HC, et al. Endoscopic or surgical step-up approach for infected necrotising pancreatitis: a multicentre randomised trial. *Lancet* 2018;391:51–8.
- [93] Onnekink AM, Boxhoorn L, Timmerhuis HC, et al. Endoscopic versus surgical step-up approach for infected necrotizing pancreatitis (ExTENSION): long-term follow-up of a randomized trial. *Gastroenterology* 2022;163:712–22. e14.
- [94] Lenhart DK, Balthazar EJ. MDCT of acute mild (nonnecrotizing) pancreatitis: abdominal complications and fate of fluid collections. *AJR Am J Roentgenol* 2008;190:643–9.
- [95] Song Y, Lee S-H. Recent treatment strategies for acute pancreatitis. *J Clin Med* 2024;13:978.
- [96] Arvanitakis M, Delhay M, De Maertelaere V, et al. Computed tomography and magnetic resonance imaging in the assessment of acute pancreatitis. *Gastroenterology* 2004;126:715–23.
- [97] Verma S, Rana SS. Disconnected pancreatic duct syndrome: updated review on clinical implications and management. *Pancreatology* 2020;20:1035–44.
- [98] Dhaka N, Samanta J, Kochhar S, et al. Pancreatic fluid collections: what is the ideal imaging technique? *World J Gastroenterol* 2015;21:13403–10.
- [99] Teoh AY, Dhir V, Jin ZD, et al. Systematic review comparing endoscopic, percutaneous and surgical pancreatic pseudocyst drainage. *World J Gastrointest Endosc* 2016;8:310–8.
- [100] Trevino JM, Tamhane A, Varadarajulu S. Successful stenting in ductal disruption favorably impacts treatment outcomes in patients undergoing transmural drainage of peripancreatic fluid collections. *J Gastroenterol Hepatol* 2010;25:526–31.
- [101] Yang D, Amin S, Gonzalez S, et al. Transpapillary drainage has no added benefit on treatment outcomes in patients undergoing EUS-guided transmural drainage of pancreatic pseudocysts: a large multicenter study. *Gastrointest Endosc* 2016;83:720–9.
- [102] Gluck M, Ross A, Irani S, et al. Dual modality drainage for symptomatic walled-off pancreatic necrosis reduces length of hospitalization, radiological procedures, and number of endoscopies compared to standard percutaneous drainage. *J Gastrointest Surg* 2012;16:248. –56; discussion 256–7.
- [103] Fabbri C, Luigiano C, Lisotti A, et al. Endoscopic ultrasound-guided treatments: are we getting evidence based—a systematic review. *World J Gastroenterol* 2014;20:8424–48.
- [104] Varadarajulu S, Bang JY, Sutton BS, et al. Equal efficacy of endoscopic and surgical cystogastrostomy for pancreatic pseudocyst drainage in a randomized trial. *Gastroenterology* 2013;145:583–90. e1.
- [105] Keane MG, Sze SF, Cieplik N, et al. Endoscopic versus percutaneous drainage of symptomatic pancreatic fluid collections: a 14-year experience from a tertiary hepatobiliary centre. *Surg Endosc* 2016;30:3730–40.
- [106] Khizar H, Zhicheng H, Chenyu L, et al. Efficacy and safety of endoscopic drainage versus percutaneous drainage for pancreatic fluid collection; a systematic review and meta-analysis. *Ann Med* 2023;55:2213898.
- [107] Wan J, Wu D, He W, et al. Comparison of percutaneous vs endoscopic drainage in the management of pancreatic fluid collections: a prospective cohort study. *J Gastroenterol Hepatol* 2020;35:2170–5.
- [108] Gkolfakis P, Chiara Petrone M, Tadic M, et al. Efficacy and safety of endoscopic drainage of peripancreatic fluid collections: a retrospective multicenter European study. *Ann Gastroenterol* 2022;35:654–62.
- [109] Khodakaram K, Bratlie SO, Hedenström P, et al. Equivalent efficacy and safety of plastic stents and lumen-apposing metal stents in the treatment of peripancreatic fluid collections: a prospective cohort study. *Ann Gastroenterol* 2024;37:362–70.
- [110] Nadkarni NA, Khanna S, Vege SS. Splanchnic venous thrombosis and pancreatitis. *Pancreas* 2013;42:924–31.
- [111] Wilson TM, Daneshmand A, Parys S, et al. Splanchnic vein thrombosis in acute pancreatitis: a review of treatment indications, methods, and outcomes in a single institution. *ANZ J Surg* 2023;93:2487–91.
- [112] Thompson RJ, Taylor MA, McKie LD, et al. Sinistral portal hypertension. *Ulster Med J* 2006;75:175–7.
- [113] Mayer P, Venkatasamy A, Baumert TF, et al. Left-sided portal hypertension: update and proposition of management algorithm. *J Visc Surg* 2024;161:21–32.
- [114] Sissingh NJ, Groen JV, Koole D, et al. Therapeutic anticoagulation for splanchnic vein thrombosis in acute pancreatitis: a systematic review and meta-analysis. *Pancreatology* 2022;22:235–43.
- [115] Abdallah M, Vantanasi K, Young S, et al. Visceral artery pseudoaneurysms in necrotizing pancreatitis: risk of early bleeding with lumen-apposing metal stents. *Gastrointest Endosc* 2022;95:1150–7.
- [116] Seifert H, Biermer M, Schmitt W, et al. Transluminal endoscopic necrosectomy after acute pancreatitis: a multicentre study with long-term follow-up (the GEPARD Study). *Gut* 2009;58:1260–6.
- [117] Baron TH, DiMaio CJ, Wang AY, et al. American Gastroenterological Association clinical practice update: management of pancreatic necrosis. *Gastroenterology* 2020;158:67–75. e1.

- [118] Bang JY, Arnoletti JP, Holt BA, et al. An endoscopic transluminal approach, compared with minimally invasive surgery, reduces complications and costs for patients with necrotizing pancreatitis. *Gastroenterology* 2019;156:1027–40. e3.
- [119] Bakker OJ, van Santvoort HC, van Brunschot S, et al. Endoscopic transgastric vs surgical necrosectomy for infected necrotizing pancreatitis: a randomized trial. *Jama* 2012;307:1053–61.
- [120] Boxhoorn L, van Dijk SM, van Grinsven J, et al. Immediate versus postponed intervention for infected necrotizing pancreatitis. *N Engl J Med* 2021;385:1372–81.
- [121] Bang JY, Lakhtakia S, Thakkar S, et al. Upfront endoscopic necrosectomy or step-up endoscopic approach for infected necrotising pancreatitis (DESTIN): a single-blinded, multicentre, randomised trial. *Lancet Gastroenterol Hepatol* 2024;9:22–33.
- [122] Siddiqui AA, Kowalski TE, Loren DE, et al. Fully covered self-expanding metal stents versus lumen-apposing fully covered self-expanding metal stent versus plastic stents for endoscopic drainage of pancreatic walled-off necrosis: clinical outcomes and success. *Gastrointest Endosc* 2017;85:758–65.
- [123] Koduri KK, Jagtap N, Lakhtakia S, et al. Biflanged metal stents versus plastic stents for endoscopic ultrasound-guided drainage of walled-off necrosis: a randomized controlled trial. *Endoscopy* 2024.
- [124] Bang JY, Navaneethan U, Hasan MK, et al. Non-superiority of lumen-apposing metal stents over plastic stents for drainage of walled-off necrosis in a randomised trial. *Gut* 2019;68:1200–9.
- [125] Gornals JB, Velasquez-Rodriguez JG, Bas-Cutrina F, et al. Plastic pigtail vs lumen-apposing metal stents for drainage of walled-off necrosis (PROMETHEUS study): an open-label, multicenter randomized trial. *Surg Endosc* 2024;38:2148–59.
- [126] Boxhoorn L, Verdonk RC, Besseling MG, et al. Comparison of lumen-apposing metal stents versus double-pigtail plastic stents for infected necrotising pancreatitis. *Gut* 2023;72:66–72.
- [127] AbiMansour J, Jaruvongvanich V, Velaga S, et al. Coaxial plastic stent placement within lumen-apposing metal stents for the management of pancreatic fluid collections: a systemic review and meta-analysis. *Clin Endosc* 2024.
- [128] Vanek P, Falt P, Vitek P, et al. EUS-guided transluminal drainage using lumen-apposing metal stents with or without coaxial plastic stents for treatment of walled-off necrotizing pancreatitis: a prospective bicentric randomized controlled trial. *Gastrointest Endosc* 2023;97:1070–80.
- [129] de Jong DM, Stassen PMC, Schoots IG, et al. Impact of long-term transmural plastic stents on recurrence after endoscopic treatment of walled-off pancreatic necrosis. *Endoscopy* 2024;56:676–83.
- [130] Chavan R, Nabi Z, Lakhtakia S, et al. Impact of transmural plastic stent on recurrence of pancreatic fluid collection after metal stent removal in disconnected pancreatic duct: a randomized controlled trial. *Endoscopy* 2022;54:861–8.
- [131] Hawa F, Chalhoub JM, Vilela A, et al. Efficacy and safety of long-term indwelling plastic stents after resolution of pancreatic fluid collections with endoscopic transmural drainage: a systematic review and meta-analysis. *Surg Endosc* 2024;38:2350–8.
- [132] Varadarajulu S, Phadnis MA, Christein JD, et al. Multiple transluminal gateway technique for EUS-guided drainage of symptomatic walled-off pancreatic necrosis. *Gastrointest Endosc* 2011;74:74–80.
- [133] Ouazzani S, Gasmi M, Barthet M, et al. Multimodal necrosectomy with full combined endoscopic necrosectomy in the management of acute necrotizing pancreatitis. *Ther Adv Gastrointest Endosc* 2023;16:26317745231182595.
- [134] Mohan BP, Madhu D, Toy G, et al. Hydrogen peroxide-assisted endoscopic necrosectomy of pancreatic walled-off necrosis: a systematic review and meta-analysis. *Gastrointest Endosc* 2022;95:1060–6. e7.
- [135] Powers PC, Siddiqui A, Sharaiha RZ, et al. Discontinuation of proton pump inhibitor use reduces the number of endoscopic procedures required for resolution of walled-off pancreatic necrosis. *Endosc Ultrasound* 2019;8:194–8.
- [136] Fährndrich M, Sandmann M. A new method for endoscopic drainage of pancreatic necrosis through a gastrostomy site using an endosponge. *Endoscopy* 2014;(Suppl 1):46. UCTN:E459.
- [137] Stassen PMC, de Jonge PJF, Bruno MJ, et al. Safety and efficacy of a novel resection system for direct endoscopic necrosectomy of walled-off pancreas necrosis: a prospective, international, multicenter trial. *Gastrointest Endosc* 2022;95:471–9.
- [138] Chen YI, Barkun AN, Adam V, et al. Cost-effectiveness analysis comparing lumen-apposing metal stents with plastic stents in the management of pancreatic walled-off necrosis. *Gastrointest Endosc* 2018;88:267–76. e1.